RESEARCH

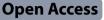



Combined treatment of nerve growth factor and transcranical direct current stimulations to improve outcome in children with vegetative state after out-of-hospital cardiac arrest

Antonietta Curatola¹, Benedetta Graglia², Giuseppe Granata³, Giorgio Conti⁴, Lavinia Capossela², Luigi Manni⁵, Serena Ferretti², Daniela Di Giuda⁶, Domenico Marco Romeo⁷, Maria Lucia Calcagni⁶, Marzia Soligo⁵, Enrico Castelli⁸, Marco Piastra⁴, Flavio Mantelli⁹, Giacomo Della Marca¹⁰, Susanna Staccioli⁸, Tiziana Romeo⁹, Marcello Pani¹¹, Fabrizio Cocciolillo¹², Aldo Mancino⁴, Antonio Gatto¹ and Antonio Chiaretti^{1,2*}

Abstract

Background Out-of-hospital cardiac arrest (OHCA) is one of the most dramatic events in pediatric age and, despite advanced neurointensive care, the survival rate remains low. Currently, no effective treatments can restore neuronal loss or produce significant improvement in these patients. Nerve Growth Factor (NGF) is a neurotrophin potentially able to counteract many of the deleterious effects triggered by OHCA. Transcranial Direct Current Stimulation (tDCS) has been reported to be neuroprotective in many neurological diseases, such as motor deficit and cognitive impairment. Children with the diagnosis of chronic vegetative state after OHCA were enrolled. These patients underwent a combined treatment of intranasal administration of human recombinant NGF (hr-NGF), at a total dose of 50 gamma/kg, and tDCS, in which current intensity was increased from zero to 2 mA from the first 5 s of stimulation and maintained constant for 20 min. The treatment schedule was performed twice, at one month distance each. Neuroradiogical evaluation with Positron Emission Tomography scan (PET), Single Photon Emission Computed Tomography (SPECT), Electroencephalography (EEG) and Power Spectral Density of the brain (PSD) was determined before the treatment and one month after the end. Neurological assessment was deepened by using modified Ashworth Scale, Gross Motor Function Measure, and Disability Rating Scale.

Results Three children with a chronic vegetative state secondary to OHCA were treated. The combined treatment with hr-NGF and tDCS improved functional (PET and SPECT) and electrophysiological (EEG and PSD) assessment. Also clinical conditions improved, mainly for the reduction of spasticity and with the acquisition of voluntary finger movements, improved facial mimicry and reaction to painful stimuli. No side effects were reported.

*Correspondence: Antonio Chiaretti antonio.chiaretti@policlinicogemelli.it

Full list of author information is available at the end of the article



© The Author(s) 2023. **Open Access** This article is licensed under a Creative Commons Attribution 4.0 International License, which permits use, sharing, adaptation, distribution and reproduction in any medium or format, as long as you give appropriate credit to the original author(s) and the source, provide a link to the Creative Commons licence, and indicate if changes were made. The images or other third party material in this article are included in the article's Creative Commons licence, unless indicated otherwise in a credit line to the material. If material is not included in the article's Creative Commons licence and your intended use is not permitted by statutory regulation or exceeds the permitted use, you will need to obtain permission directly from the copyright holder. To view a copy of this licence, visit http://creativecommons.org/licenses/by/4.0/. The Creative Commons Public Domain Dedication waiver (http://creativecommons.org/publicdomain/zero/1.0/) applies to the data made available in this article, unless otherwise stated in a credit line to the data.

Conclusions These promising preliminary results and the ease of administration of this treatment make it worthwhile to be investigated further, mainly in the early stages from OHCA and in patients with better baseline neurological conditions, in order to explore more thoroughly the benefits of this new approach on neuronal function recovery after OHCA.

Keywords Human-recombinant nerve growth factor, Intranasal Administration, Neuroprotection, Transcranial Direct current stimulations, Out-Off Hospital Cardiac arrest

Introduction

Out-of-hospital cardiac arrest (OHCA) is one of the most significant problems in industrialized countries [1-3]. The incidence of pediatric OHCA has been reported to be 8.0–10.6 per 100,000 children per year [4]. Although the survival rate of pediatric OHCA varies between age groups and the reasons for cardiac arrest, it remains very low (reported as 6.4 - 8%) [5, 6], depending on patient age, time of resuscitation and initial cardiac rhythm [4]. Children suffering from OHCA show long-term sequelae, more pronounced in behavioral, neurological and neuropsychological functions, that influence their quality of life [7] with a significantly negative impact in healthcare costs and emotional burden of family members [8]. The brain damage of OHCA-patients depends on the primary injury by the direct insult on neuronal, glial and vascular cells, and the secondary injury, which may include hypoxia, re-perfusion, edema, and diffuse ischemia [9] shaping the extent and severity of the cell impairment [10]. Secondary brain damage frequently causes the loss of cerebral neurons and can be associated with a progressive decrease in cognitive and motor functions. Targeting some of these secondary injury processes can play a pivotal role in the prevention or control of damageinduced cell death and brain tissue degeneration. Currently, no effective therapies can restore neuronal loss or produce significant improvement in these patients. Some advanced treatments, such as therapeutic hypothermia [11], neurotrophic factor administration and transcranial direct current stimulation (tDCS), have been proposed to improve the outcome of patients with brain injuries [12, 13], but the effects of such treatments has not been yet adequately established and evaluated. tDCS is a noninvasive cerebral stimulation method that acts by providing a direct current from a generator through electrodes placed on the scalp [12]. tDCS have been applied in adult patients with different neurologic impairment, such as deficit of memory, motor deficit to upper and lower extremity and difficulty in swallowing [13–17]. tDCS has also been tested as an option for a wide amount of different pediatric neurologic disorders, such as attention deficit and cognitive impairment [18–20]. Nerve Growth Factor (NGF) is the first discovered and most studied neurotrophin, with biological activities on central and peripheral nervous systems. The potential therapeutic applications of this neurotrophin have held for decades the promise to support neuronal growth, differentiation and survival of brain cells and neuronal sprouting [21, 22]. The ability of NGF to restore the function of injured neurons suggests that it may also counteract the deleterious neurologic damages triggered by OHCA.

NGF also regulates the glial response [23] both by arresting the cell cycle of astrocytes and therefore the process of reactive astrogliosis [24], and by stimulating the anti-inflammatory phenotype of microglia and blocking the release of pro-inflammatory cytokines [25]. NGF also stimulates angiogenesis and vasculogenesis [26], by inducing the production of vascular-endothelial growth factor (VEGF) [27-29], and supporting the proliferation and migration of endothelial cells [30]. Despite the promising potential of a NGF treatment, the poor permeability of the blood-brain barrier, when NGF is injected systemically [31], and the invasiveness of intraventricular administration, represented major obstacles to the development of NGF-based treatment to test in clinical trials targeting the central nervous system (CNS). Over the years, strategies for an effective NGF delivery to the brain have been investigated. Among the possible routes of administration of neurotrophins and other drugs targeting the CNS, intranasal delivery represents a noninvasive and easily accessible approach, which, however, is largely dependent on the specific physico-chemical and structural characteristics of each drug [32]. In preclinical studies, intranasal administration of NGF has shown its localization to reach the cerebral parenchyma, mainly by diffusing in the perivascular and perineural spaces of the olfactory and trigeminal nerves [33, 34]. In line with this, and suggesting an additional route, it has also been shown in rodents that ocular administration of NGF allows to reach basal ganglia and septum by retrograde transport through the optic nerves and optic pathways [35].

Given intranasally in rodents, NGF has been shown to reduce brain edema and improve motor and neurocognitive functions in rats with experimental induced brain hypoxia [36, 37]. Preclinical studies, performed by Dompé Farmaceutici Spa, confirmed that NGF delivered intranasally in mice and rats reaches the brain with preferential distribution to thalamus and hypothalamus (data not shown). Pre-clinical studies on the effect of intranasal NGF administration have been carried out in an openhead model of experimental traumatic brain injury (TBI) [36, 38, 39], in which NGF improved β -amyloid deposition and aquaporins-4-induced oedema and lowered tau phosphorylation in injured rat brain. Intranasal NGF treatment has only been previously attempted in two children with severe motor and cognitive impairment after TBI and meningitis, respectively, both showing an improvement in their clinical and neurological functions [40, 41]. According to experimental evidences and based on our previous experiences we report, for the first time ever, the effects of combined treatment of intranasal human-recombinant NGF (hr-NGF) and tDCS on brain functions of three children with chronic vegetative state [42] secondary to OHCA.

Materials and methods

Study design and eligibility

This is a prospective interventional study. Children affected by chronic vegetative state [42], secondary to OHCA, aged between 1 and 3 years were enrolled. We included only children whose deficits were stabilized, not responding to any treatment in place and have a clinical, neuroradiological and instrumental documentation that supported the diagnosis of a vegetative state. The written informed consent signed by parents was required for enrollment of the patients. The study was conducted in accordance with Good Clinical Practice, the Declaration of Helsinki and our local hospital regulations.

Study procedures

Children underwent intranasal administration of hr-NGF (Oxervate by Dompè Farmaceutici, Milan, Italy) associated with tDCS in two cycles of ten days each. Neurological evaluation with instrumental examinations such as Magnetic Resonance Imaging (MRI), Positron Emission Tomography scan (PET), Single Photon Emission Computed Tomography (SPECT), Electroencephalography (EEG) and Power Spectral Density (PSD) was determined before the first cycle of treatment and one month after the end of the second one. The primary outcome was to identify any evidence of changes in clinical and neurological conditions and, also, modifications in neuroradiological findings and electroencephalographic patterns after the treatment. The secondary outcome was to study the safety and the tolerability of the treatment.

Intranasal hr-NGF administration

Each patient received intranasal clinical grade hr-NGF aqueous solution at a dose of 50 gamma/kg. For treatment by intranasal administration, the commercial product OXERVATE, consisting of cenegermin-bkbj (rhNGF) ophthalmic solution 0.002% (20 mcg/mL) was used (Dompè Farmaceutici SpA, Milano, Italy).

This total amount was administered infusing a defined amount of the product for each nostril three times daily over 10 days, according to the total amount required (defined by the weight of each patient). This treatment schedule will be performed twice, at one month distance each. The hr-NGF was administered directly into the nostril by Mucosal Atomization Device (MAD), used to deliver medication via a fine spray (30 µicron) to facilitate the absorption of the drug.

This amount is considered sufficient to reach and stimulate NGF receptors, mainly Tyrosine receptor kinase A (TrkA), in most cerebral cholinergic and serotoninergic areas of the brain, as previously reported in literature [43, 44]. Before NGF administration nostrils were washed with 1 mL of saline solution, successively aspirated, to avoid any interference with the drug absorption.

Transcranial direct current stimulation

Each patient underwent to anodal tDCS of left dorsolateral prefrontal cortex (DLPF). tDCS was performed with a constant current electrical stimulator (NeuroConn, DC Stimulator MC), by using saline-soaked surface sponge electrodes (5×7 cm). The anode (stimulating electrode) was positioned over the left DLPF cortex (F3, according to the 10–20 international system for EEG placement) while the cathode (i.e., reference electrode), was placed over the contralateral shoulder.

During tDCS, the current intensity was increased from zero to 2 mA from the first 5 s of stimulation and maintained constant for 20 min. At the end of stimulation the current was ramped down from 2 mA to 0 in 5 s before stopping the stimulation. Impedances were kept always under 10 k Ω . The same protocol was applied each day, for 10 consecutive days.

Neurological assessment

The neurological assessment was deepened by using modified Ashworth Scale and the Gross Motor Function Measure (GMFM) (eFigures 1 and 2), performed before the first cycle and after the second one. The modified Ashworth Scale is the most commonly accepted clinical tool used to measure the increase of muscle tone and to determine the efficacy of treatments in patients with spasticity [45, 46].

The GMFM is an observational clinical tool designed to quantitatively evaluate changes in gross motor function in children with cerebral palsy [47]. The GMFM shows sufficient validity, responsiveness, and reliability for assessment of motor skills of children with cerebral palsy undergoing rehabilitation. Infants were also classified according to the Gross Motor Function Classification System (GMFCS) to classify each child's level of gross motor function with skill levels from I to V, assessing the children's gross motor function by observation [48] (eFigure 3). In addition, the study aims to detect the presence of changes in their quality of life measured by the Disability Rating Scale (**DRS**, eFigure 4) to assess the clinical conditions before the first and after the second cycle of therapy, with the collaboration of the parents/ caregivers. The DRS was developed as a method of rating the effects of traumatic brain injury to determine how long recovery might take [49].

Safety assessment

Patients were assessed by medical history and physical examination at baseline, at the beginning of the second cycle of therapy and one month after the end of the treatment. Safety was evaluated by the analysis of adverse events and symptoms connected to study medication. Every clinical change during the administration of hr-NGF and tDCS was recorded. The investigator and the parents of the child evaluated treatment tolerability.

Neuroradiological assessment

The neurological assessment in all treated children was highlighted by using PET, SPECT, EEG, and PSD. For all technical details of these procedures see Supplementary Materials.

Results

In this study we included three children suffering from a chronic vegetative state secondary to OHCA. Two of them (66.7%) were male; their mean age at the time of enrollment was 36 months. The average time between the brain damage suffered and the start of combined treatment with hr-NGF and tDCS was 32 months (range 26-36). All children enrolled were hospitalized in the first two months of life in pediatric intensive care unit (PICU) after a cardiac arrest, following milk inhalation in two cases and of unknown etiology in another. Their Glasgow Coma Scale (GCS) at the admission in PICU was 4. All children after OHCA presented severe neurological outcomes with dysphagia, inability to speech, reflex movements without response to command, and minimally conscious state in the presence of a vegetative state. All underwent tracheostomy for continuous mechanical ventilation and gastrostomy for enteral nutrition. In all cases, cerebral MRI scan showed severe damages to the grey matter, especially involving the basal ganglia, thalamus and brain stem, secondary to acute and severe hypoxia in children. This diffuse loss of brain tissue was strongly associated to a compensatory enlargement of the cerebrospinal fluid (CSF) spaces resulting in hydrocephalus 'ex vacuo' (data not shown). At the time of enrolment all children presented a mean Glasgow Outcome Scale (GOS) of 2. Neurological evaluation showed a vegetative state with psychomotor delay, areflexia, dysphagia, diffuse and severe limb hypertone and tendency to hypothermia and bradicardia. All patients were subjected to PET, SPECT, EEG, PSD and clinical neurological examination before and after the combined treatment, according to the same schedule. In all three patients, first SPECT and PET pointed out a marked and global reduction in tracer uptake at the cortical, subcortical and cerebellar levels (Figs. 1 and 2). After the two cycles of treatment, in all cases SPECT and PET showed a marked increase in tracer uptake in specific brain areas. All detailed descriptions of neuroimaging are reported in Figs. 1 and 2.

In addition, the clinical neurological assessment showed a reduction in involuntary movements on mobilization and a slight increase in polydistrict joint excursion. Some passive facial brushing movements and semi-sitting posture for prolonged periods were possible. In addition, all children showed the acquisition of voluntary movements of their fingers, improved facial mimicry with opening of the eyes, small grimaces, little smiles, emission of sounds, and reaction to painful stimuli. The mean GMFM pre-treatment was 2.93% (V level for GMCS for infant cerebral palsy). An improvement of GMFM in a range from 18 to 28% was evidenced after the treatment (Fig. 3a). An average improvement in spasticity (assessed by modified Ashworth Scale) of 3 points was reported, with progressive improvement of muscle hypertonus (Fig. 3b). For all patients, an improvement in muscle spasticity, facial expressiveness and responsiveness was also documented by caregivers. In fact, according to the DRS, all three patients collected an initial score suggestive of an extreme vegetative state (25-29 points). At the end of the treatment, there was a mean improvement of 4 points in their DRS, with a consequent change of category from Extreme Vegetative State to Severe Disability (17-21 points) (Fig. 3c).

Topographical analysis of the PSD distribution of the EEG signal documented a reduction in the PSD of the slow frequency bands (delta and theta) in post treatment records, a more modest reduction in the PSD of the alpha band, and an increase in the fast band activities (beta). These changes had a different distribution, as highlighted in Fig. 4. No adverse effects were reported during the study period.

Discussion

Our study reports, for the first time to our knowledge, the effects of combined treatment with intranasal hr-NGF and tDCS in three children affected by chronic vegetative state after prolonged OHCA. The devastating neurologic sequelae caused by cardiac arrest and associated cerebral hypoperfusion have been recognized since the early development of modern resuscitation techniques [50]. The persistence of unfavorable outcome after years from the event, despite advances in cardio-pulmonary resuscitation, led the American Heart Association to recognize brain injury after cardiac arrest as an important area for

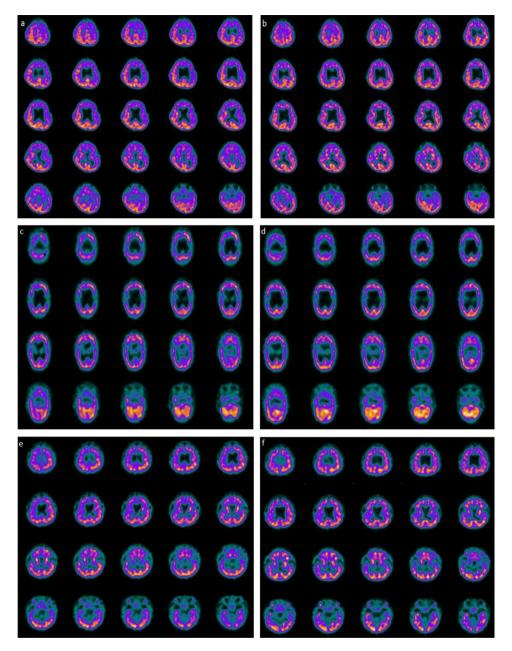

Fig. 1 Perfusion SPECT images before and after combined treatment with hr-NGF and tDCS. (a)^{99m}Tc-HMPAO SPECT images (transaxial slices) of the first patient, before the combined treatment, showed a moderate reduction in radiotracer uptake (hypoperfusion) in the left frontal and temporal cortices, as well as in the left caudate nucleus, left putamen and right thalamus. (b) After the combined treatment, a mild increase in ^{99m}Tc-HMPAO uptake was detected in the left frontal cortex (+10%), left temporal cortex (+9%), left caudate nucleus (+17%), left putamen (+13%) and right thalamus (+12%). (c)^{99m}Tc-HMPAO SPECT images (transaxial slices) of the second patient, before the combined treatment with hr-NGF and tDCS, showed a moderate-to-severe reduction in radiotracer uptake (hypoperfusion) in the right and left frontal cortices, right and left parietal cortices, left occipital cortex, caudate nucleus, putamen and thalamus, bilaterally. (d) After the combined treatment, a slight increase in radiotracer uptake was detected in the right frontal cortex (+6%), left parieto-occipital cortex (+8%) and cerebellum (+11%). (e) In the third patient, ^{99m}Tc-HMPAO SPECT images (transaxial slices), before the combined treatment with hr-NGF and tDCS, showed a mild reduction in radiotracer uptake (hypoperfusion) in the right frontal cortices, right parietal cortex, right and left frontal cortices, right and left frontal cortices, right and left temporal poles, in the thalami and cerebellar hemispheres. (f) After the combined treatment, a slight increase in radiotracer uptake was detected in the right and left frontal cortices (7+% and +8%, respectively), right parietal cortex (+7%), right temporal pole (+11%) and cerebellum (+7%) (b)

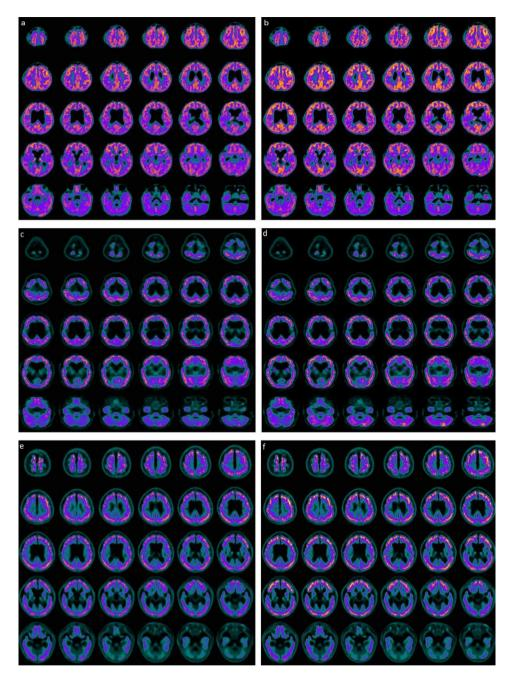

Fig. 2 Brain 18 F-FDG PET axial slices before and after combined treatment with hr-NGF and tDCS. (a) In the first patient, before the combined treatment, a moderate global reduction in 18 F-FDG uptake was observed in all cortical regions, while radiotracer uptake was slightly decreased in all subcortical areas. (b) After the combined treatment, an increase in radiotracer uptake was detected in the right and left frontal cortices (right: +12%), right and left parietal cortices (right: +26%; left: +25%), right and left occipital cortices (right: +26%; left: +27%). (c) Brain 18 F-FDG PET axial slices of the second patient, before the combined treatment with hr-NGF and tDCS, showed a severe global reduction in 18 F-FDG uptake in all cortical and subcortical regions, more pronounced in the latter. (d) After the combined treatment, an increase in radiotracer uptake was detected in the caudate nucleus, bilaterally (right: +51%; left: +51%) and cerebellum (+20%). (e) In the third patient, brain 18 F-FDG PET axial slices before the combined treatment showed a mild global reduction in 18 F-FDG uptake in all cortical regions and a more severe reduction in all subcortical regions. (f) After the combined treatment, an increase in radiotracer uptake was detected (right: +15%; left: +26%; left: +26%; left: +29%; left: +29%; left: +24%), bilateral parietal cortex (right: +15%; left: +15%;

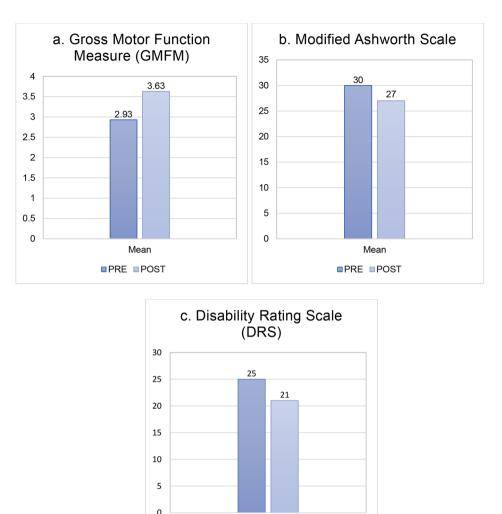

Fig. 3 Changes of the clinical scales used to detect the improvement of children after the treatment with hr-NGF and tDCS. (a) A mean improvement of 23% of GMFM (from 2.93–3.63%) was recorded after the treatment. (b) A mean improvement of 3 points on modified Ashworth Scale showed a post treatment reduction of hypertonus. (c) An improvement of 4 points in DRS was observed in all treated patients

Mean

both clinical and experimental researches [51]. Global cerebral hypoxia and ischemia after OHCA results in heterogeneous injury to the brain. Large projection neurons of the cerebral cortex, cerebellar Purkinje cells, and the CA-1 area of the hippocampus are the most vulnerable sites [52], while the subcortical areas, such as the brain stem, thalamus, and hypothalamus, are more resistant to injury [53]. To date, there are no therapeutic or pharmacologic approaches to improve neurologic outcome in this kind of patients. Despite advanced and upto-date critical, neuro-intensive and rehabilitative care, our patients showed no neurological improvement about 30 months after OHCA, so we decided to start an experimental combined treatment with intranasal hr-NGF administration and tDCS. This new therapeutic approach was followed by a relevant improvement of functional (PET/CT and SPECT/CT) and electrophysiological (EEG and PSD) results, with a concomitant amelioration of the patients' clinical and neurological conditions. In fact, after this combined treatment, all children showed the acquisition of voluntary movements of their fingers, improved facial mimicry with facial brushing movements, small grimaces and little smiles, semi-sitting posture for prolonged time, with consequent better interaction with their parents and caregivers, as testified by the changes in GMFM and DRS. Moreover, the most important clinical improvement to highlight in all patients is the significant reduction of their muscle spasticity, as reported by the modifications of Ashworth Scale. Following the treatment with hr-NGF and tDCS a marked amelioration in the muscle hypertone was evidenced, with a progressive reduction of their spasticity. This result correlates well

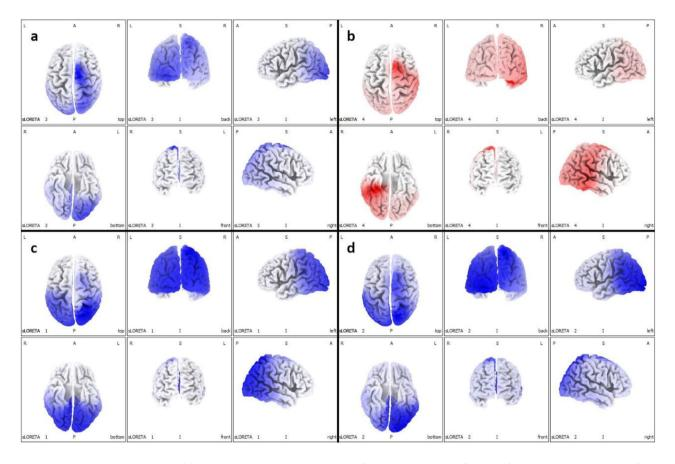

Fig. 4 Topographical representation of the Power Spectral Density distribution of EEGs signals. The modifications of PSD show a mild reduction of slow frequency alpha band in medial frontal gyrus (Brodmann area 6) and cingulate gyrus (Brodmann area 24), bilaterally (a). Considerable reduction of slow frequency bands delta in superior parietal lobule and precuneus (Brodmann area 7) bilaterally (c), and theta in superior parietal lobule (Brodmann area 7), fusiform and lingual gyrus (Brodmann area 18), bilaterally (d). Increase signals in the fast band activities beta especially in limbic lobe and hippocampal gyrus (Brodmann area 20, 35 and 36) in right hemisphere (b)

with the increased uptake in glucose metabolism and vascularization in the cerebellum and thalamus bilaterally and with the improvement of brain perfusion in the same areas. Both these changes have been documented by PET and SPECT investigations at the level of the two aforementioned structures and by the improvement in brain electric activity documented via PSD at the level of Brodmann's areas, which is in communication with the thalamus. To this regard, it is important to mention that muscle tone is closely related to these two structures: on one hand the cerebellum which actively participate in the regulation of posture and muscle tone and, on the other hand, the thalamus which is in communication with the premotor and supplementary motor cortex (Brodmann area 6), with an established connection to both voluntary and non-voluntary movements. The extensive role of neuroprotective effects of NGF, in both central and peripheral nervous systems, has already been widely reported, mainly as part of neuronal damage caused by OHCA [54, 55]. Delivering neurotrophic factors into the brain has classically been a significant challenge owing to the presence of the blood-brain and blood-cerebrospinal fluid barriers, limiting the drug penetration into the CNS [36, 56]. Accumulated experiences have pointed to the existence of a direct pathway from the nose to the brain that can facilitate the release of drugs into the CNS. Although the exact mechanisms are not completely understood, growing evidences suggest that these pathways involve olfactory nerve terminations, trigeminal nerve fibers, vascular and lymphatic pathways, that allow NGF to be actively transported into the whole cerebral parenchyma [34, 57, 58]. In experimental animal models, intranasal NGF administration showed different actions after severe OHCA, such as attenuating amyloid β 42 deposits and brain edema, inhibiting the transcription and expression of pro-inflammatory cytokines, minimizing mitochondria-mediated apoptosis and, finally, reducing the elevation of interleukin 1β and other proinflammatory cytokines [38, 39]. Intranasal NGF, delivered to rat brain parenchyma, reaches the olfactory bulb, cortex, cerebellum, brain stem, hippocampus, amygdala and striatal level in significantly high concentrations

[59]. At the striatal level, one of the possible targets of NGF could be cholinergic interneurons expressing TrkA receptor in detectable amounts, both during development and in adulthood [60, 61]. Alterations of brain cholinergic neurons have been reported as a consequence of brain trauma and ischemia [62-64], and striatal cholinergic dysfunction is associated with various forms of dystonia and spasticity [65], which are a common longterm neurological sequelae in patients suffering from chronic vegetative state after OHCA [66]. It can therefore be hypothesized that NGF improves motor behaviour in these patients by acting directly on NGF-responsive striatal neuronal populations or indirectly by regulating the striatal microenvironment, improving OHCAinduced astrogliosis, and limiting the increase in tissue GFAP content [24]. tDCS has been reported to be neuroprotective in many experimental neurological diseases, by reducing caspase-3 positive neurons after ischemia/ reperfusion injury and by alleviating cerebral inflammation and neuronal apoptosis. Recently, it has also been reported that Brain-Derived Neurotrophic Factor (BDNF) signaling pathway in the cerebral penumbra area is upregulated, suggesting that BDNF/TrkB signals and their downstream PI3K/Akt signaling pathway play a pivotal role in electrical stimulation-related neuroprotection [67]. Applying anodal tDCS, over the rodent hippocampus/prefrontal cortex, enhanced BDNF expression in the stimulated brain regions, so improving cognitive function in rat brain [46]. tDCS influences neuronal plasticity and cognitive functions not only involving thalamus-cortical structures, by the restoring synapses plasticity through the repolarization of the NMDA receptors [12]. They also up-regulating endogenous neurotrophic factors biosynthesis, further contributing to the improvement of upper and lower extremity spasticity, as showed in our patients and as previously reported in the literature [68-70]. These intriguing results obtained with this combined therapy open a new potential rescue treatment in children suffering from severe neurological impairment after OHCA. Neuroradiological, electrophysiological, and clinical changes observed in these children have been so remarkable and occurred in a relatively short time (about two months after the end of therapy) that is conceivable they are related to the neuroprotective effects of the combined treatment, rather than to a "spontaneous recovery" occurred after such a long time from the initial hypoxicischemic event.

In conclusion, our results are considered promising and will hopefully pave the way to further clinical research to evaluate the potential effectiveness of intranasal hr-NGF administration and tDCS for improving clinical outcome in children with severe neurological impairment after OHCA. The current results are, in fact, preliminary and will be supportive to the initiation of a full clinical development program in a well-controlled setting. Additional evidence may also come to support our current results, by a parallel ongoing open label clinical studies in children with severe traumatic brain injury, as well as from the formal toxicological and pharmacodynamic studies performed for regulatory purposes by Dompé Farmaceutici Spa.

The ease of administration of our combined treatment makes it certainly worthwhile to be investigated further, mainly in the early stages from OHCA and in patients with better baseline neurological conditions, in order to explore more thoroughly the benefits of this new therapeutic approach on cerebral function recovery in children with vegetative state after OHCA.

Limitations of the study

Because of the low sample size our data may not be generalizable to all children with chronic vegetative state after OHCA so, to minimize the selection bias of patients, clear guidelines for the assessment and treatment of this kind of patients must be used, considering that is very difficult to know the actual duration of OHCA and the time elapsed from the start of cardiopulmonary resuscitation, with obvious repercussions on the outcome of these children. Moreover, due to the heterogeneity of stimulation protocols and lack of wider randomized clinical trials, more data on the efficacy and safety of tDCS are required to assess the impact of this technique on neurocognitive development and motor function recovery in children. Furthermore, understanding the right dose of NGF to utilize and also the administration schedule represents, even today, an important challenge to be faced. The difficulties in treating this kind of patients and the limitations of the techniques used to determine the efficacy of this combined treatment may limit the development of this type of study, but defining the relationships between hr-NGF administration and tDCS in the injured brain could allow the individualization of new strategies for the treatment of patients suffering from vegetative state after OHCA.

Abbreviations

CNS	Central nervous system
CSF	Cerebrospinal fluid
DRS	Disability Rating Scale
DLPF	Dorsolateral prefrontal cortex
EEG	Electroencephalography
GCS	Glasgow Coma Scale
GOS	Glasgow Outcome Scale
GMFCS	Gross Motor Function Classification System
GMFM	Gross Motor Function Measure
hr-NGF	Human-recombinant NGF
MRI	Magnetic Resonance Imaging
MAD	Mucosal Atomization Device
NGF	Nerve Growth Factor
OHCA	Out-of-hospital cardiac arrest
PICU	Pediatric Intensive Care Unit
PET	Positron Emission Tomography scan

PSD	Power Spectral Density
SPECT	Single Photon Emission Computed Tomography
tDCS	Transcranial direct current stimulation
TBI	Traumatic brain injury
TrkA	Tyrosine receptor kinase A
VEGF	Vascular-endothelial growth factor

Supplementary Information

The online version contains supplementary material available at https://doi.org/10.1186/s13062-023-00379-5.

Supplementary Material 1
Supplementary Material 2
Supplementary Material 3
Supplementary Material 4
Supplementary Material 5
Supplementary Material 6

Acknowledgements

The Authors wish to tank Dompè Farmaceutici Spa (Milan, Italy) for the technical support provided in all stages of this study and nuclear medicine technician Alberto Fragano for the PET and SPECT image processing.

Authors' contributions

AC: study conception and design, analysis and interpretation of the data, draft and editing of the manuscript, funding acquisition, project administration, bibliographic work. AC, BG, LC, SF, AG: experimental work, analysis and interpretation of the data, data curation, draft and editing of the manuscript, bibliographic work. LM, MS: experimental work, analysis and interpretation of the data, data curation. GG, DMR, GDM, SS: experimental work, interpretation of the data. Ec: experimental work, analysis and interpretation of the data. EC: experimental work, analysis and interpretation of the data, editing of the manuscript. DDG, MLC, FC: Nuclear Medicine expert, experimental work, and analysis and interpretation of the data. FM, TR: analysis and interpretation of the data, editing of the manuscript. MP: drug setting and storage. All authors contributed to the article and approved the submitted version.

Funding

This work was funded by the Italian Ministry of Health, Grant RF-2018-12366594 "Nerve growth factor in pediatric severe traumatic brain injury: translational and clinical studies on a candidate biomarker and therapeutic drug". Clinical grade hr-NGF was provided by Dompé Farmaceutici Spa.

Data availability

N/A.

Declarations

Ethics approval N/A.

. ., / ..

Consent to participate

Written informed consent to participate was obtained from patients' parents.

Consent for publication

Written informed consent was obtained from the parents of the patients for their anonymized information to be published in this article.

Competing interests

The authors declare no competing interests.

Author details

¹Dipartimento di Pediatria, Fondazione Policlinico Universitario "A. Gemelli" IRCCS, Rome, Italy

²Dipartimento di Pediatria, Università Cattolica del Sacro Cuore, Rome, Italv ³Istituto di Neurologia, Fondazione Policlinico Universitario "A. Gemelli" IRCCS, Rome, Italy ⁴Dipartimento di Scienze dell'Emergenza, Anestesiologiche e Rianimazione, Terapia Intensiva Pediatrica, Fondazione Policlinico Universitario "A. Gemelli" IRCCS, Rome, Italy ⁵Istituto di Farmacologia Traslazionale, Consiglio Nazionale delle Ricerche (CNR), Rome, Italy ⁶UOC di Medicina Nucleare, Fondazione Policlinico Universitario "A Gemelli" IRCCS - Università Cattolica del Sacro Cuore, Rome, Italy ⁷Unità di Neurologia Pediatrica, Fondazione Policlinico Universitario "A. Gemelli" IRCCS, Rome, Italy ⁸Dipartimento di Neuroriabilitazione Intensiva, Ospedale Pediatrico "Bambino Gesù", Rome, Italy ⁹Dompé Farmaceutici Spa, Via Campo di Pile, snc, L'Aquila 67100, Italy ¹⁰Dipartimento di Scienze dell'Invecchiamento, Neurologiche, Ortopediche e della Testa-Collo, Fondazione Policlinico Universitario Agostino Gemelli, IRCCS, Rome, Italy ¹¹Direttore Farmacia Policlinico Universitario Agostino Gemelli, IRCCS, Rome, Italy

¹²UOC di Medicina Nucleare, Fondazione Policlinico Universitario Agostino Gemelli IRCCS, Rome, Italy

Received: 22 March 2023 / Accepted: 1 May 2023 Published online: 10 May 2023

References

- Hazinski MF, Nolan JP, Aickin R et al. Part 1: Executive Summary: 2015 International Consensus on Cardiopulmonary Resuscitation and Emergency Cardiovascular Care Science With Treatment Recommendations. Circulation 2015;132(16_suppl_1).
- Monsieurs KG, Nolan JP, Bossaert LL, et al. European Resuscitation Council Guidelines for Resuscitation 2015. Resuscitation. 2015;95:1–80.
- Neumar RW, Shuster M, Callaway CW et al. Part 1: Executive Summary: 2015 American Heart Association Guidelines update for Cardiopulmonary Resuscitation and Emergency Cardiovascular Care. Circulation 2015;132(18_suppl_2).
- 4. Atkins DL, Everson-Stewart S, Sears GK, et al. Epidemiology and outcomes from out-of-hospital cardiac arrest in children: the Resuscitation Outcomes Consortium Epistry-Cardiac arrest. Circulation. 2009;119(11):1484–91.
- Jayaram N, McNally B, Tang F, Chan PS. Survival after out-of-hospital cardiac arrest in children. J Am Heart Assoc. 2015;4(10):e002122.
- McNally B, Robb R, Mehta M, et al. Out-of-hospital cardiac arrest surveillance. Cardiac arrest Registry to enhance survival (CARES), United States, October 1, 2005-December 31, 2010. MMWR Surveill Summ. 2011;60(8):1–19.
- Silverstein FS, Slomine BS, Christensen J, et al. Functional outcome trajectories after out-of-hospital Pediatric Cardiac arrest. Crit Care Med. 2016;44(12):e1165–74.
- Atkins DL, Berger S. Improving outcomes from out-of-hospital cardiac arrest in young children and adolescents. Pediatr Cardiol. 2012;33(3):474–83.
- Moppett IK. Traumatic brain injury: assessment, resuscitation and early management. Br J Anaesth. 2007;99(1):18–31.
- Ladak AA, Enam SA, Ibrahim MT. A review of the Molecular Mechanisms of Traumatic Brain Injury. World Neurosurg. 2019;131:126–32.
- Callaway CW, Donnino MW, Fink EL et al. Part 8: Post–Cardiac Arrest Care: 2015 American Heart Association guidelines update for Cardiopulmonary Resuscitation and Emergency Cardiovascular Care. Circulation 2015;132(18_suppl_2).
- Aloi D, Della Rocchetta AI, Ditchfield A, Coulborn S, Fernández-Espejo D. Therapeutic use of Transcranial Direct Current Stimulation in the rehabilitation of prolonged disorders of consciousness. Front Neurol. 2021;12:632572.
- Leśniak M, Polanowska K, Seniów J, Członkowska A. Effects of repeated anodal tDCS coupled with cognitive training for patients with severe traumatic brain injury: a pilot randomized controlled trial. J Head Trauma Rehabil. 2014;29(3):E20–29.
- Middleton A, Fritz SL, Liuzzo DM, Newman-Norlund R, Herter TM. Using clinical and robotic assessment tools to examine the feasibility of pairing tDCS with upper extremity physical therapy in patients with stroke

and TBI: a consideration-of-concept pilot study. NeuroRehabilitation. 2014;35(4):741–54.

- Ulam F, Shelton C, Richards L, et al. Cumulative effects of transcranial direct current stimulation on EEG oscillations and attention/working memory during subacute neurorehabilitation of traumatic brain injury. Clin Neurophysiol. 2015;126(3):486–96.
- Sacco K, Galetto V, Dimitri D, et al. Concomitant use of Transcranial Direct current stimulation and computer-assisted training for the rehabilitation of attention in traumatic brain injured patients: behavioral and neuroimaging results. Front Behav Neurosci. 2016;10:57.
- Kang EK, Kim DY, Paik NJ. Transcranial direct current stimulation of the left prefrontal cortex improves attention in patients with traumatic brain injury: a pilot study. J Rehabil Med. 2012;44(4):346–50.
- Hameed MQ, Dhamne SC, Gersner R, et al. Transcranial magnetic and direct current stimulation in children. Curr Neurol Neurosci Rep. 2017;17(2):11.
- Zewdie E, Ciechanski P, Kuo HC, et al. Safety and tolerability of transcranial magnetic and direct current stimulation in children: prospective single center evidence from 3.5 million stimulations. Brain Stimul. 2020;13(3):565–75.
- 20. Bikson M, Grossman P, Thomas C, et al. Safety of Transcranial Direct Current Stimulation: evidence based Update 2016. Brain Stimul. 2016;9(5):641–61.
- 21. Manni L, Rocco ML, Bianchi P, et al. Nerve growth factor: basic studies and possible therapeutic applications. Growth Factors. 2013;31(4):115–22.
- Mattson MP, Scheff SW. Endogenous neuroprotection factors and traumatic Brain Injury: mechanisms of Action and Implications for Therapy. J Neurotrauma. 1994;11(1):3–33.
- Pöyhönen S, Er S, Domanskyi A, Airavaara M. Effects of neurotrophic factors in glial cells in the central nervous system: expression and properties in neurodegeneration and Injury. Front Physiol. 2019;10:486.
- 24. Cragnolini AB, Volosin M, Huang Y, Friedman WJ. Nerve growth factor induces cell cycle arrest of astrocytes. Devel Neurobio. 2012;72(6):766–76.
- Rizzi C, Tiberi A, Giustizieri M, et al. NGF steers microglia toward a neuroprotective phenotype. Glia. 2018;66(7):1395–416.
- Emanueli C, Salis MB, Pinna A, Graiani G, Manni L, Madeddu P. Nerve growth factor promotes angiogenesis and arteriogenesis in ischemic hindlimbs. Circulation. 2002;106(17):2257–62.
- 27. Graiani G, Emanueli C, Desortes E, et al. Nerve growth factor promotes reparative angiogenesis and inhibits endothelial apoptosis in cutaneous wounds of type 1 diabetic mice. Diabetologia. 2004;47(6):1047–54.
- Ogunshola OO, Stewart WB, Mihalcik V, Solli T, Madri JA, Ment LR. Neuronal VEGF expression correlates with angiogenesis in postnatal developing rat brain. Brain Res Dev Brain Res. 2000;119(1):139–53.
- Nag S, Eskandarian MR, Davis J, Eubanks JH. Differential expression of vascular endothelial growth Factor-A (VEGF-A) and VEGF-B after brain injury. J Neuropathol Exp Neurol. 2002;61(9):778–88.
- Dollé JP, Rezvan A, Allen FD, Lazarovici P, Lelkes PI. Nerve growth factor-induced migration of endothelial cells. J Pharmacol Exp Ther. 2005;315(3):1220–7.
- 31. Pan W, Banks WA, Kastin AJ. Permeability of the blood–brain barrier to neurotrophins. Brain Res. 1998;788(1–2):87–94.
- Thorne RG, Frey WH. Delivery of neurotrophic factors to the central nervous system: pharmacokinetic considerations. Clin Pharmacokinet. 2001;40(12):907–46.
- Lochhead JJ, Thorne RG. Intranasal delivery of biologics to the central nervous system. Adv Drug Deliv Rev. 2012;64(7):614–28.
- Lochhead JJ, Davis TP. Perivascular and perineural pathways involved in brain delivery and distribution of drugs after Intranasal Administration. Pharmaceutics. 2019;11(11):598.
- Lambiase A, Pagani L, Di Fausto V, et al. Nerve growth factor eye drop administrated on the ocular surface of rodents affects the nucleus basalis and septum: biochemical and structural evidence. Brain Res. 2007;1127(1):45–51.
- 36. Tian L, Guo R, Yue X, et al. Intranasal administration of nerve growth factor ameliorate β -amyloid deposition after traumatic brain injury in rats. Brain Res. 2012;1440:47–55.
- Young J, Pionk T, Hiatt I, Geeck K, Smith JS. Environmental enrichment aides in functional recovery following unilateral controlled cortical impact of the forelimb sensorimotor area however intranasal administration of nerve growth factor does not. Brain Res Bull. 2015;115:17–22.
- Lv Q, Lan W, Sun W, et al. Intranasal nerve growth factor attenuates tau phosphorylation in brain after traumatic brain injury in rats. J Neurol Sci. 2014;345(1–2):48–55.

- Lv Q, Fan X, Xu G, et al. Intranasal delivery of nerve growth factor attenuates aquaporins-4-induced edema following traumatic brain injury in rats. Brain Res. 2013;1493:80–9.
- 40. Chiaretti A, Conti G, Falsini B, et al. Intranasal nerve growth factor administration improves cerebral functions in a child with severe traumatic brain injury: a case report. Brain Injury. 2017;31(11):1538–47.
- Chiaretti A, Eftimiadi G, Buonsenso D, Rendeli C, Staccioli S, Conti G. Intranasal nerve growth factor administration improves neurological outcome after GBS meningitis. Childs Nerv Syst. 2020;36(9):2083–8.
- 42. Giacino JT, Katz DI, Schiff ND, et al. Comprehensive systematic review update summary: Disorders of consciousness: report of the Guideline Development, Dissemination, and implementation Subcommittee of the American Academy of Neurology; the American Congress of Rehabilitation Medicine; and the National Institute on Disability, Independent Living, and Rehabilitation Research. Neurology. 2018;91(10):461–70.
- Eriksdotter Jönhagen M, Nordberg A, Amberla K, et al. Intracerebroventricular infusion of nerve growth factor in three patients with Alzheimer's Disease. Dement Geriatr Cogn Disord. 1998;9(5):246–57.
- 44. Chiaretti A, Antonelli A, Genovese O, et al. Nerve growth factor and doublecortin expression correlates with improved outcome in children with severe traumatic brain injury. J Trauma. 2008;65(1):80–5.
- Meseguer-Henarejos AB, Sánchez-Meca J, López-Pina JA, Carles-Hernández R. Inter- and intra-rater reliability of the Modified Ashworth Scale: a systematic review and meta-analysis. Eur J Phys Rehabil Med. 2018;54(4):576–90.
- Ansari NN, Naghdi S, Arab TK, Jalaie S. The interrater and intrarater reliability of the Modified Ashworth Scale in the assessment of muscle spasticity: limb and muscle group effect. NeuroRehabilitation. 2008;23(3):231–7.
- 47. Russell DJ, Rosenbaum PL, Cadman DT, Gowland C, Hardy S, Jarvis S. The gross motor function measure: a means to evaluate the effects of physical therapy. Dev Med Child Neurol. 1989;31(3):341–52.
- Palisano R, Rosenbaum P, Walter S, Russell D, Wood E, Galuppi B. Development and reliability of a system to classify gross motor function in children with cerebral palsy. Dev Med Child Neurol. 1997;39(4):214–23.
- 49. Wright J. Disability rating scale. In: Kreutzer JS, DeLuca J, Caplan B, editors. Encyclopedia of clinical neuropsychology. New York, NY: Springer; 2011.
- Geocadin RG, Koenig MA, Jia X, Stevens RD, Peberdy MA. Management of Brain Injury after Resuscitation from Cardiac arrest. Neurol Clin. 2008;26(2):487–506.
- 51. Part 1. Introduction to the International Guidelines 2000 for CPR and ECC: a Consensus on Science. Circulation. 2000;102(Supplement 1):I–1. 11.
- Wijdicks EF, Campeau NG, Miller GM. MR imaging in comatose survivors of cardiac resuscitation. AJNR Am J Neuroradiol. 2001;22(8):1561–5.
- Fujioka M, Okuchi K, Sakaki T, Hiramatsu K, Miyamoto S, Iwasaki S. Specific changes in human brain following reperfusion after cardiac arrest. Stroke. 1994;25(10):2091–5.
- Węgrzyn D, Kutwin-Chojnacka A, Bilski J, Mroszczyk K, Węgrzyn K. Neurotrophic factors in the treatment of acute brain hypoxia secondary to cardiac arrest: a case report. JMedLife. 2019;12(3):233–5.
- Oderfeld-Nowak B, OrzyŁowska-ŚLiwińska O, SoŁtys Z, et al. Concomitant upregulation of astroglial high and low affinity nerve growth factor receptors in the CA1 hippocampal area following global transient cerebral ischemia in rat. Neuroscience. 2003;120(1):31–40.
- Pradier P, Jalenques I, Dalle M, Reuling R, Despres G, Romand R. Distribution and metabolism patterns of plasma 7S- and beta-NGF in the adult male rat. J Physiol Paris. 1994;88(5):273–7.
- Dhuria SV, Hanson LR, Frey WH 2. Intranasal delivery to the central nervous system: mechanisms and experimental considerations. J Pharm Sci. 2010;99(4):1654–73.
- Hanson LR, Fine JM, Svitak AL, Faltesek KA. Intranasal administration of CNS therapeutics to awake mice. JoVE 2013;(74):4440.
- 59. Chen XQ, Fawcett JR, Rahman YE, Ala TA, Frey IIWH. Delivery of nerve growth factor to the brain via the olfactory pathway. JAD. 1998;1(1):35–44.
- Steininger TL, Wainer BH, Klein R, Barbacid M, Palfrey HC. High-affinity nerve growth factor receptor (trk) immunoreactivity is localized in cholinergic neurons of the basal forebrain and striatum in the adult rat brain. Brain Res. 1993;612(1–2):330–5.
- Holtzman DM, Kilbridge J, Li Y, et al. TrkA expression in the CNS: evidence for the existence of several novel NGF-responsive CNS neurons. J Neurosci. 1995;15(2):1567–76.
- 62. Arciniegas DB. The cholinergic hypothesis of cognitive impairment caused by traumatic brain injury. Curr Psychiatry Rep. 2003;5(5):391–9.

- Shin SS, Dixon CE. Alterations in Cholinergic Pathways and therapeutic strategies targeting Cholinergic System after Traumatic Brain Injury. J Neurotrauma. 2015;32(19):1429–40.
- 64. Pepeu G, Grazia Giovannini M. The fate of the brain cholinergic neurons in neurodegenerative diseases. Brain Res. 2017;1670:173–84.
- 65. Yalcin-Cakmakli G, Rose SJ, Villalba RM, et al. Striatal cholinergic interneurons in a knock-in mouse model of L-DOPA-responsive dystonia. Front Syst Neurosci. 2018;12:28.
- Silver JK, Lux WE. Early onset dystonia following traumatic brain injury. Arch Phys Med Rehabil. 1994;75(8):885–8.
- Wang LC, Wei WY, Ho PC, Wu PY, Chu YP, Tsai KJ. Somatosensory cortical Electrical Stimulation after Reperfusion attenuates Ischemia/Reperfusion Injury of Rat Brain. Front Aging Neurosci. 2021;13:741168.
- Chan MMY, Yau SSY, Han YMY. The neurobiology of prefrontal transcranial direct current stimulation (tDCS) in promoting brain plasticity: a systematic

review and meta-analyses of human and rodent studies. Neurosci Biobehav Rev. 2021;125:392–416.

- 69. Alashram AR, Padua E, Aburub A, Raju M, Annino G. Transcranial direct current stimulation for upper extremity spasticity rehabilitation in stroke survivors: A systematic review of randomized controlled trials [published online ahead of print, 2022 Mar 14]. PM R 2022;10.
- Salazar Fajardo JC, Kim R, Gao C, et al. The Effects of tDCS with NDT on the improvement of motor development in cerebral palsy. J Mot Behav. 2022;54(4):480–9.

Publisher's Note

Springer Nature remains neutral with regard to jurisdictional claims in published maps and institutional affiliations.